# **Shoulder Ultrasound Rotator Cuff Tendon**

Monica Kalume Brigido, MD Michigan Medicine, Ann Arbor - MI

# No disclosure

#### Outline

- Rotator cuff Tendon: Supraspinatus Tendon
- Ultrasound technique and normal ultrasound appearance
- Cases
- Live Demonstration: Complete shoulder ultrasound examination

#### Shoulder Ultrasound

- Rotator cuff pathology
  - Accuracy can reach 100% for full thickness tears (Teefey et al) and 91% for partial thickness tear (Vlychou et al)
  - Sensitivity and specificity equal those of MRI in assessment of the rotator cuff

- Routine shoulder protocol
  - Full examination: check list
    - 12–15 MHz linear-array high-frequency transducer

# **Greater Tuberosity Anatomy**

- Familiarity with facet anatomy
- and bone landmarks

- 3 facets from A > P:
  - Superior facet
  - Middle facet
  - Inferior facet

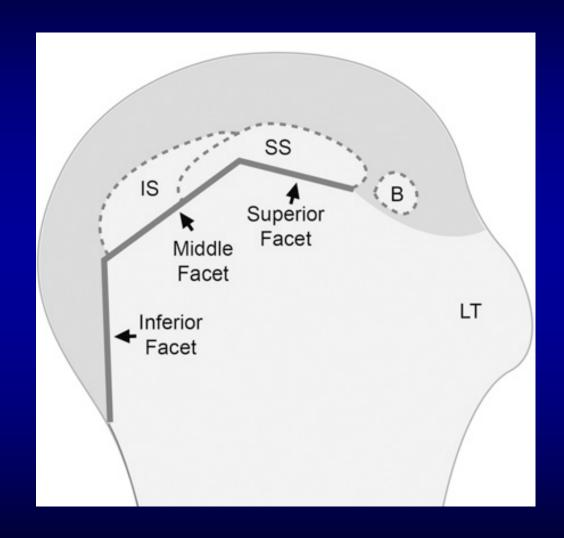

# Supraspinatus Tendon Footprint

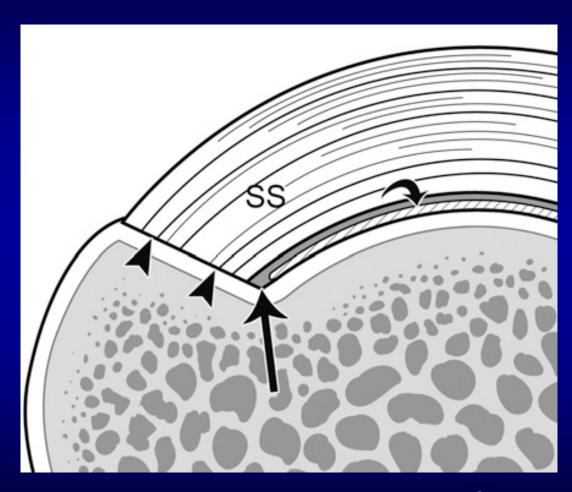

Long axis: Footprint attachment at GT

- Many rotator cuff tears involve this area
- Hyaline articular cartilage covers the humeral head

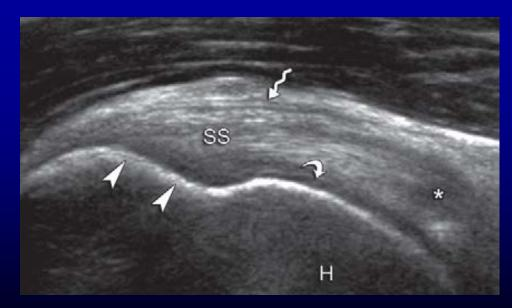

# Supraspinatus Tendon – Arm positioning

#### Long Axis

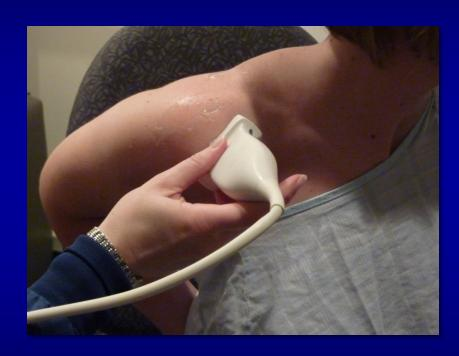

Crass position: dorsal aspect of the ipsilateral hand is placed behind the back

- ✓ Easy GT
- √ Not comfortable
- ✓ Not good for RI

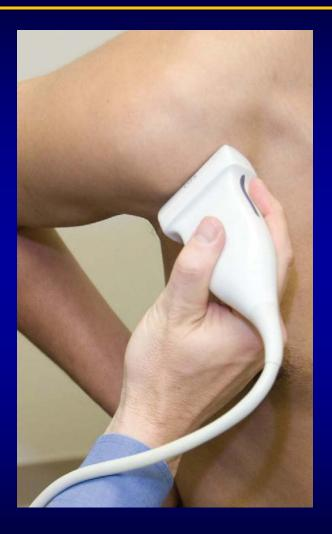

Modified Crass position: hand placed in the buttock region

√ Good for RI; more confortable

#### Fibrillar and hyperechoic

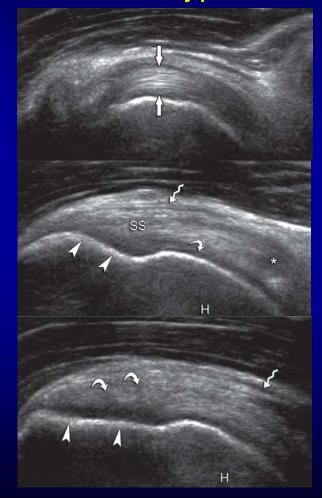

# Supraspinatus Tendon – Short Axis

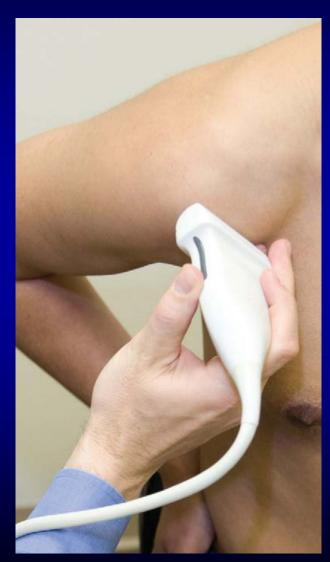

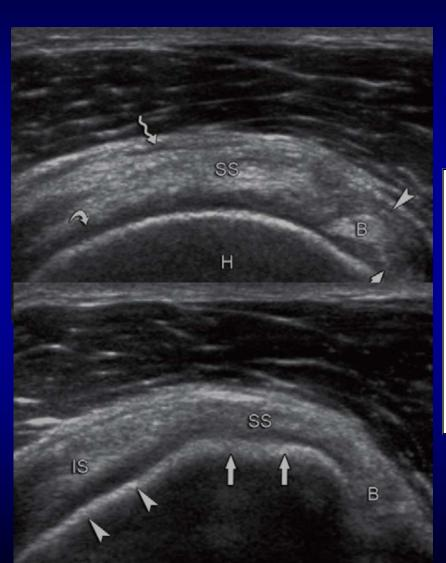



# Problems & Pitfalls

- Misdiagnosis of RC pathology:
  - Incomplete evaluation of the entire greater tuberosity ~ 2.5 cm in width (anterior to posterior) and the anterior fibers (rotator interval)
  - Anisotropy:
    - normal hyperechoic tendon appears artifactually hypoechoic tendon is not perpendicular to the sound beam
      - SST footprint
      - SST/IST overlap fibers & subscapularis tendon, LHBT

- Tendinosis: Hypoechogenicity and thickening without fibers discontinuity
  - ✓ Can coexist with tears
- Partial thickness tear:
  - ✓ Bursal surface, articular surface or intrasubstance
  - ✓ No communication between the bursal and articular surface tears
- Full thickness tear
- Complete tear: Full-thickness, full-width
- Massive tear: Complete with retraction

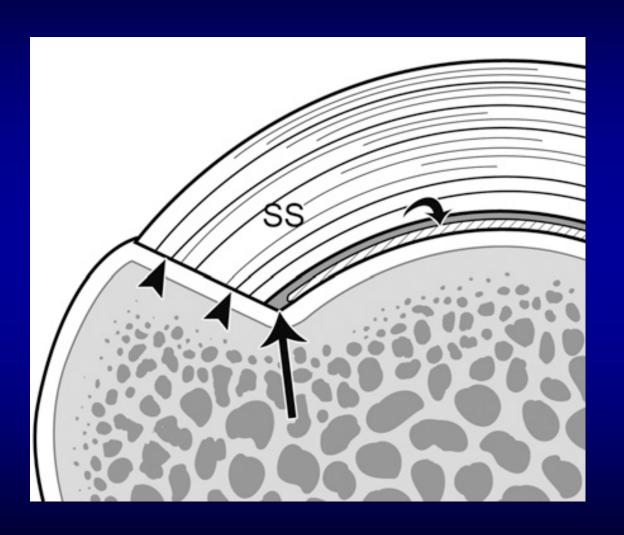

- Tendinosis: Hypoechogenicity and thickening without fibers discontinuity
  - ✓ Can coexist with tears
- Partial thickness tear:
  - ✓ Bursal surface, articular surface or intrasubstance
  - ✓ No communication between the bursal and articular surface tears
- Full thickness tear
- Complete tear: Full-thickness, full-width
- Massive tear: Complete with retraction

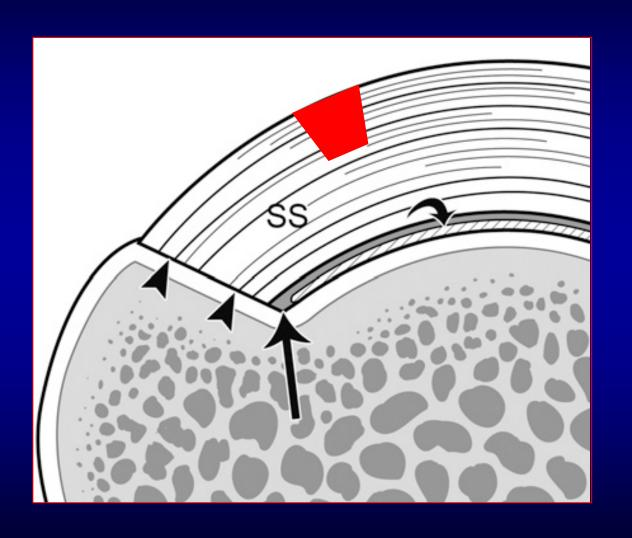

- Tendinosis: Hypoechogenicity and thickening without fibers discontinuity
  - ✓ Can coexist with tears
- Partial thickness tear:
  - ✓ Bursal surface, articular surface or intrasubstance
  - ✓ No communication between the bursal and articular surface tears
- Full thickness tear
- Complete tear: Full-thickness, full-width
- Massive tear: Complete with retraction

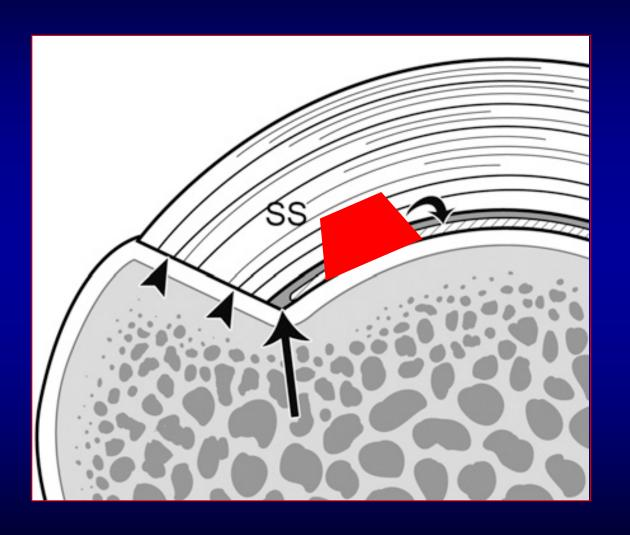

- Tendinosis: Hypoechogenicity and thickening without fibers discontinuity
  - ✓ Can coexist with tears
- Partial thickness tear:
  - ✓ Bursal surface, articular surface or intrasubstance
  - ✓ No communication between the bursal and articular surface tears
- Full thickness tear
- Complete tear: Full-thickness, full-width
- Massive tear: Complete with retraction

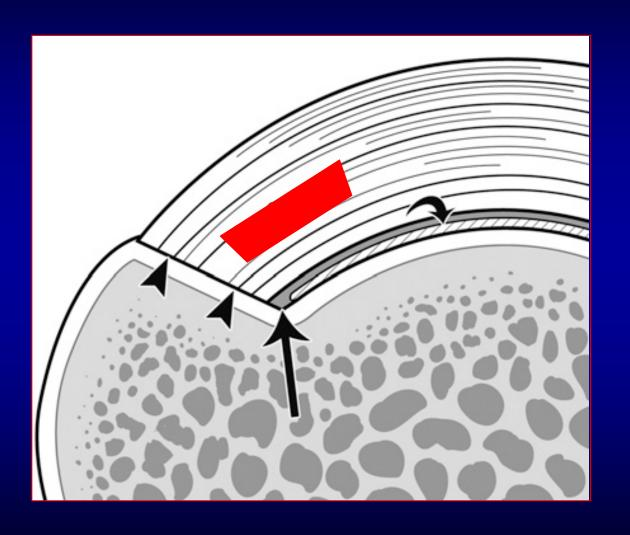

- Tendinosis: Hypoechogenicity and thickening without fibers discontinuity
  - ✓ Can coexist with tears
- Partial thickness tear:
  - ✓ Bursal surface, articular surface or intrasubstance
  - ✓ No communication between the bursal and articular surface tears
- Full thickness tear
- Complete tear: Full-thickness, full-width
- Massive tear: Complete with retraction

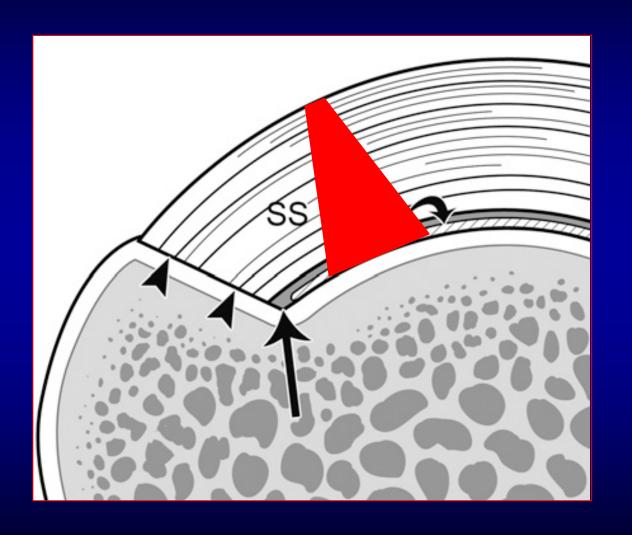

#### **Tendon Tear**

- Indirect ultrasound signs:
  - Greater tuberosity cortical irregularity
  - Sagging of SA/SD bursa
  - Cartilage interface sign: bright aspect of the humeral cartilage
  - Fluid in the joint and in the bursa

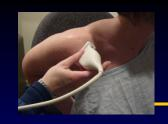

# Supraspinatus Tendinosis

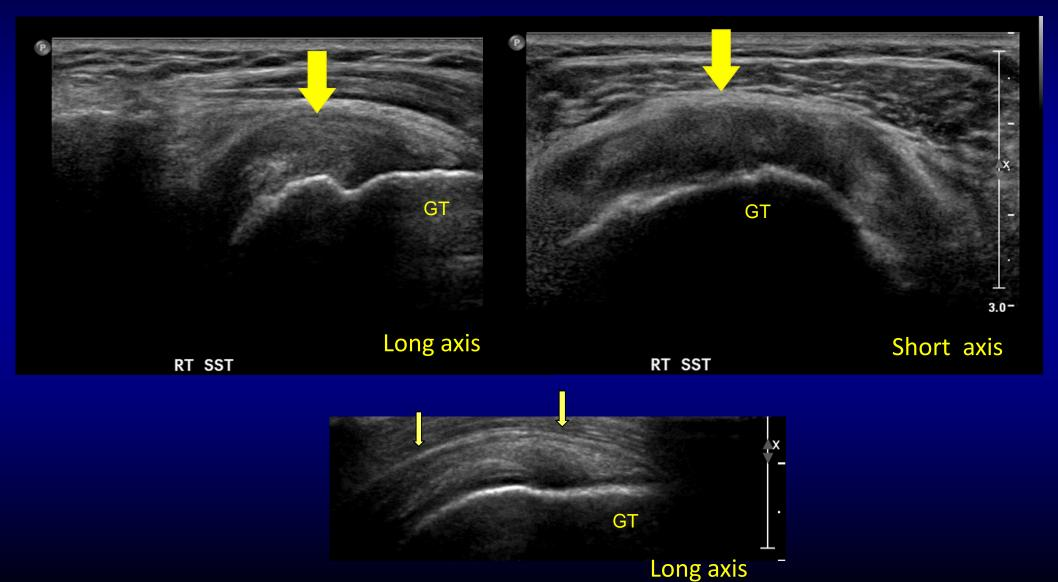

# Partial Bursal Side Supraspinatus Tendon tear

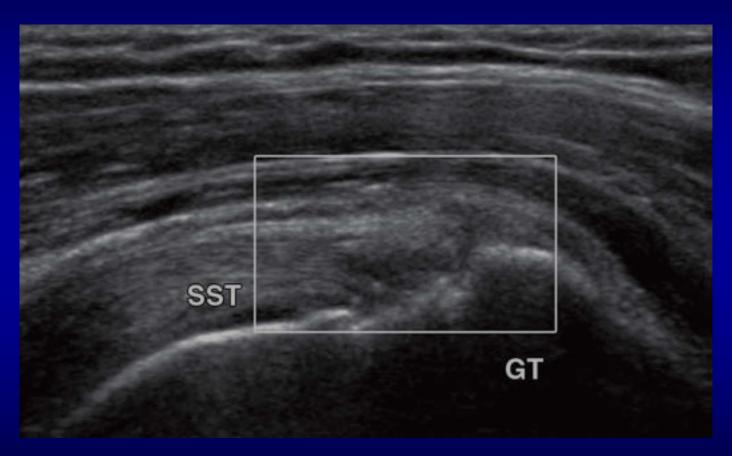

**GT** Cortical irregularity

### Partial Thickness Articular Tear

- Hypoechoic or anechoic defect not transversing the entire tendon thickness
- Cartilage interface sign

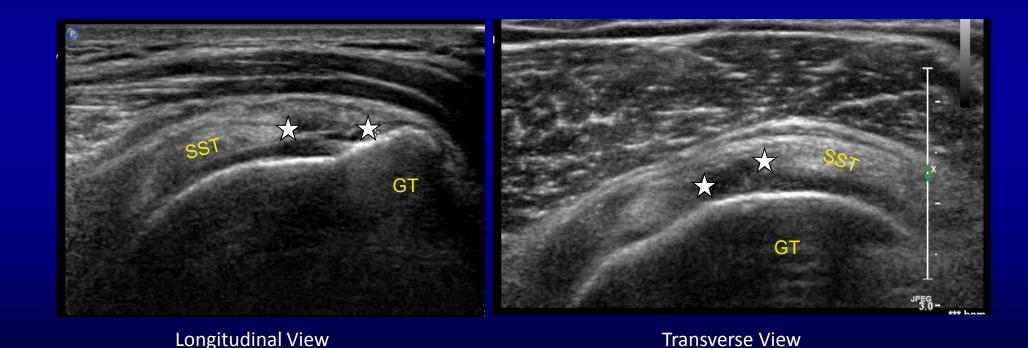

# Supraspinatus Tendon Tear

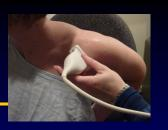

# Torn anterior fibers of Supraspinatus

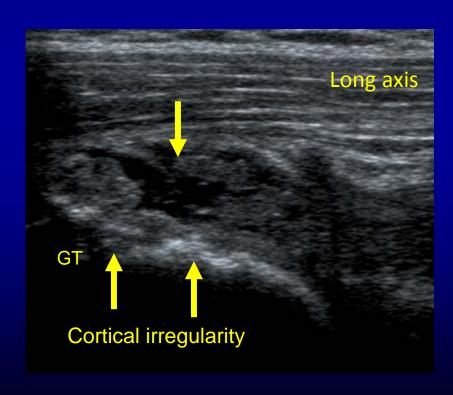

#### Normal anterior fibers of Supraspinatus

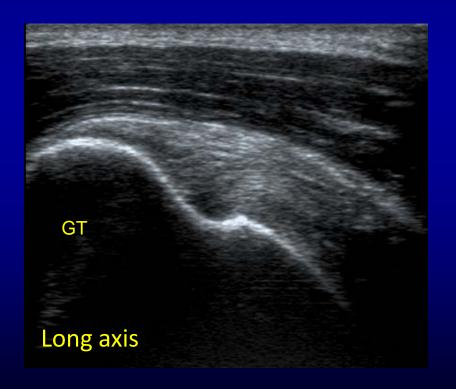

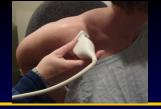

# Massive SST Tear

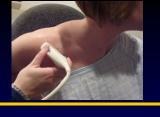

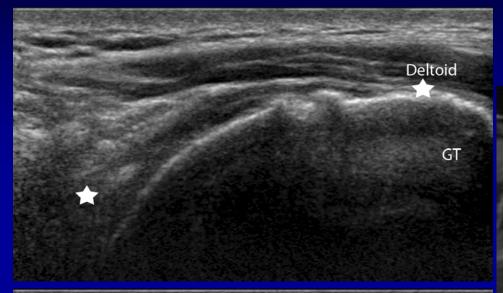

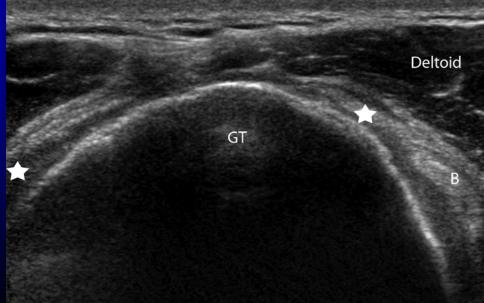

# Deltoid overlying Greater Tuberosity [GT]

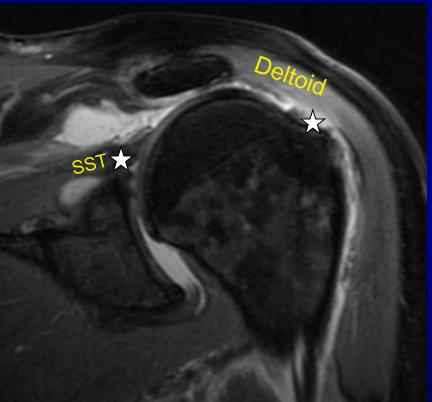

GT- Greater Tuberosity SST -- Supraspinatus



# Full Thickness SST Tear



# Supraspinatus Muscle Atrophy

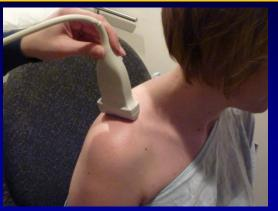

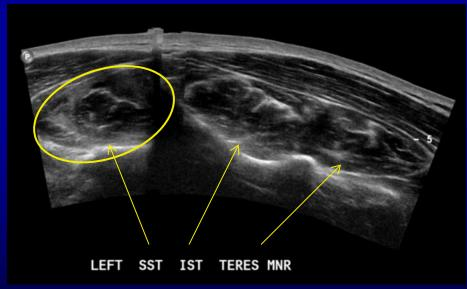

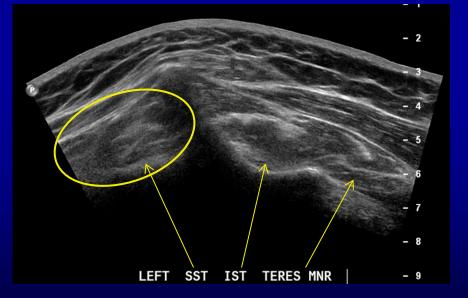

Normal

SST muscle Atrophy

# SST/IST Full Thickness tear

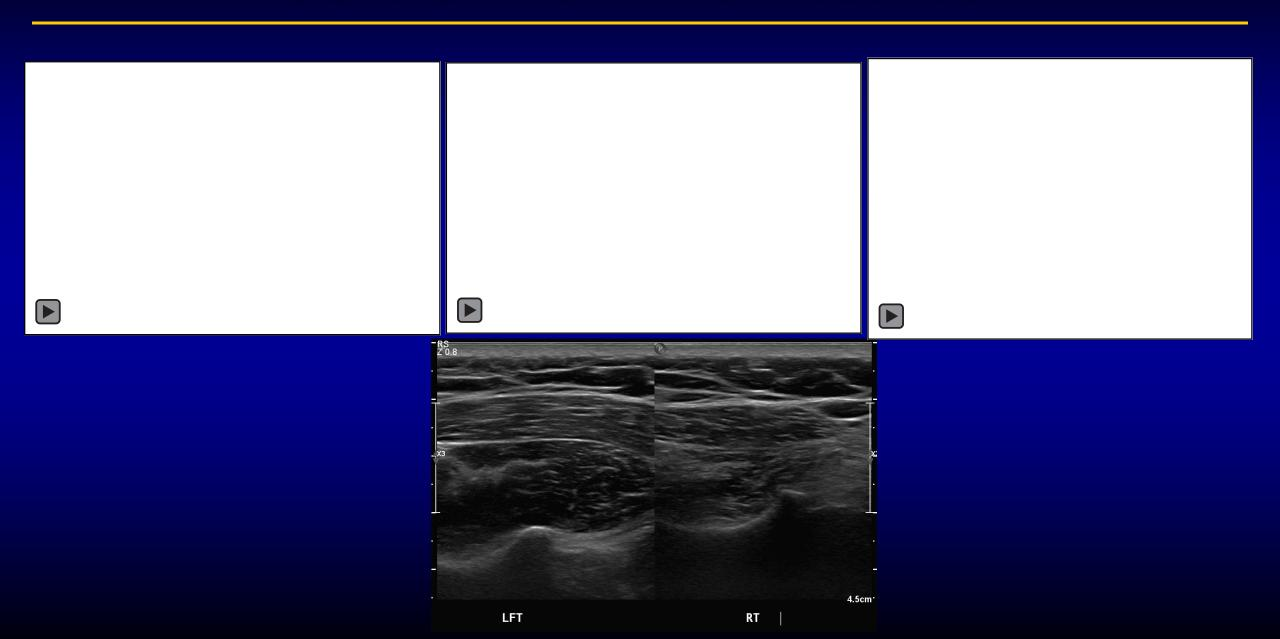

#### Shoulder Ultrasound

- Excellent imaging tool to evaluate rotator cuff pathology
- High accuracy:
  - Experience of ultrasound performer
  - Familiarity with normal anatomy and bony landmarks
  - Knowledge of pitfalls

# Thank you